

## CASE REPORT

# AIRWAY MANAGEMENT IN ANKYLOSING SPONDYLITIS WITH INTUBATING LARYNGEAL MASK AIRWAY - A CASE REPORT

Dr. Veena Asthana \*, Dr. Sanjay Agrawal \*, Dr. D K Singh \*, Dr. J P Sharma \*\*

## INTRODUCTION

Patients of Ankylosing Spondylitis (AS) are difficult to intubate as a result of cervical spine rigidity, leading to inadequate extension of head and non-alignment of oral/pharyngeal and laryngeal planes. They are usually managed along the awake limb of difficult airway algorithm 1. Here we present a case report of 60 years male presenting for laproscopic cholecystectomy, with severe Ankylosing Spondylitis who refused awake fiberoptic intubation and was successfully intubated using Intubating Laryngeal Mask Airway (ILMA) under general anaesthesia.

## CASE REPORT

A 60 years old male presented to surgical outpatient department with history of pain on right side of upper abdomen and dyspepsia for last one year. Clinical examination and investigation diagnosed cholecystitis with cholelithiasis. He was scheduled for laparoscopic cholecystectomy. Pre anaesthetic examination revealed the patient to be a known case of Ankylosing Spondylitis for past 40 years with progressive thoracolumbar kyphosis limiting his ability to lie in supine position and necessitating use of

two pillows beneath his head for support. Airway examination showed adequate mouth opening with poor dentation, Mallampati grade IV and restricted neck mobility. A preoperative assessment of difficult intubation was made. On explaining the possibility of difficult intubation, the patient refused to give conscious fiberoptic intubation. Use of ILMA under general anaesthesia for intubation was planned. On the day of surgery patient was premedicated with oral ranitidine 150 mg and alprazolam 0.5 mg two hours before surgery with a sip of water and injection glycopyrrolate 0.2 mg intramuscularly one hour before. In the operation room the patient was made to lie supine with the head adequately supported on pillows and routine monitoring like electrocardiogram, noninvasive blood pressure, and pulse oximetry were instituted. Anaesthesia was induced with patient breathing spontaneously incremental concentration of sevoflurane with 50% nitrous oxide in oxygen. With the disappearance of eyelash reflex, relaxation of jaw tone and inspired concentration of sevoflurane 3% Intubating laryngeal mask size 4 was inserted using single handed rotational technique and cuff was inflated with 30 ml of air. Adequacy of ventilation was checked by absence of pericuff leak on ventilation with airway pressure of 15 cm of water and square wave capnograph waveform. A small bolus of propofol (30 mg) was now administered to deepen the plane of anaesthesia for intubation. A normal flexometallic tube (with short bevel) of size 7.5 was passed through the ILMA and the patient could be intubated successfully in first attempt itself. Position of tube was confirmed by auscultation and capnography. Muscle relaxation was insti-

\* Assistant Professor

\*\* Professor

Department of Anesthesia, Himalayan Institute of Medical Sciences, Jollygrant, Dehradun, Uttarakhand, India.

### For correspondence:

Dr. Veena Asthana

Assistant Professor, Department of Anesthesia

Himalayan Institute of Medical Sciences,

Jollygrant, Dehradun, Uttarakhand, India.

E-mail: drvasthana@yahoo.co.in

tuted with inj. vecuronium bromide 0.1 mg, ILMA was removed and maintenance of anaesthesia was done with 66% nitrous oxide in oxygen, sevoflurane and inj. morphine 0.1 mg/kg. Intra operative period was uneventful. At the end of surgery, remaining effect of neuromuscular blockade was reversed with inj. neostigmine 2.5 mg and glycopyrrolate 0.4 mg, patient extubated and shifted to PACU.

## DISCUSSION

Difficult airway is a challenge to anaesthesiologists. Reduced range of motion, or fixed cervical spine in patients of AS is a major problem in anaesthesia.<sup>2,3,4</sup> Such patients are usually managed along the awake limb of difficult airway algorithm. A problem of intubation with standard laryngoscope in such cases is due to nonalignment of the oral/pharyngeal and laryngeal axes making intubation difficult. Various options available for intubation in such cases are:

- a. Blind nasal intubation
- b. Use of light wand
- c. Awake fiber optic intubation
- d. LMA
- e. ILMA
- f. Retrograde intubation
- g. Surgical airway—tracheostomy

Use of fiberoptic intubation is the gold standard alternative technique for intubation in these cases, against which all other techniques are compared. The efficacy of ILMA as ventilatory device and aid to blind intubation is well proven and comparable to fiberoptic intubation.<sup>5,6</sup> The advantage of ILMA is due to (a) easy insertion in patients with immobile neck<sup>7</sup> (b) better use as airway intubator<sup>8</sup> (c) easy maneuver to adjust the position of mask in relation to glottic opening.<sup>9</sup> The disadvantage is its limited use in cases of limited mouth opening (<20mm), presence of large cervical osteophytes or patients with fixed extension deformity of neck.<sup>10</sup>

Reported success rate of blind tracheal intuba-

tion via ILMA varies between 89.51%-100%.<sup>9,11</sup> Use of various devices or different types of endotracheal tubes have reported with different success rates. Various methods used for intubation through ILMA are

1. Specialized flexometallic tubes<sup>9</sup>
2. Standard short bevel flexometallic tubes<sup>12</sup>
3. Standard PVC endotracheal tubes<sup>13,14</sup>
4. Gum elastic bougie through ILMA<sup>15</sup>
5. Cook airway exchanger<sup>4</sup>
6. Fiberoptic bronchoscope through ILMA

Different types of endotracheal tubes have been used by investigators for blind intubation through ILMA. Use of specialized reinforced silicone tube with modified bevel is the standard. Use of short bevel reinforced endotracheal tube with leading edge at side was successfully used by us in this case. Murashima<sup>12</sup> et al have reported low success with such tubes; however we have been using them for sometime and have not encountered any difficulty in intubation. The crux of success is always to align ILMA with glottic opening before attempting intubation. High success rate of intubation has also been achieved with use of standard PVC tubes in reverse position for intubation through ILMA. Advantage of use of PVC tube is low cost, easy availability, disposable, more sizes of tubes to choose.

Choice of LMA/ILMA for airway management, in cases of AS is determined by oropharyngeal axis, first described by Ishimura<sup>16</sup> et al. An angle between oral and pharyngeal axis >90 degree is required for insertion of LMA/ILMA. Any condition where angle is smaller than 90 degree, alternative ways (retrograde intubation, transtracheal jet ventilation, surgical airway) must be considered for intubation<sup>17</sup>. We chose inhalational induction with sevoflurane in this case to minimize the risk of sudden loss of airway. Use of propofol is also acceptable; however chances of apnoea are higher. Use of muscle relaxant for blind intubation with ILMA is controversial. If the desired depth of anaesthesia is achieved, use of muscle relaxant is not required for intubation. We used a small bolus of propofol for achievement of acquired depth

of anaesthesia and hence muscle relaxant was not required.

## CONCLUSION

In conclusion inhalation induction with sevoflurane followed by intubation through ILMA is a reasonable option in patients of AS who refuse awake fiberoptic intubation.



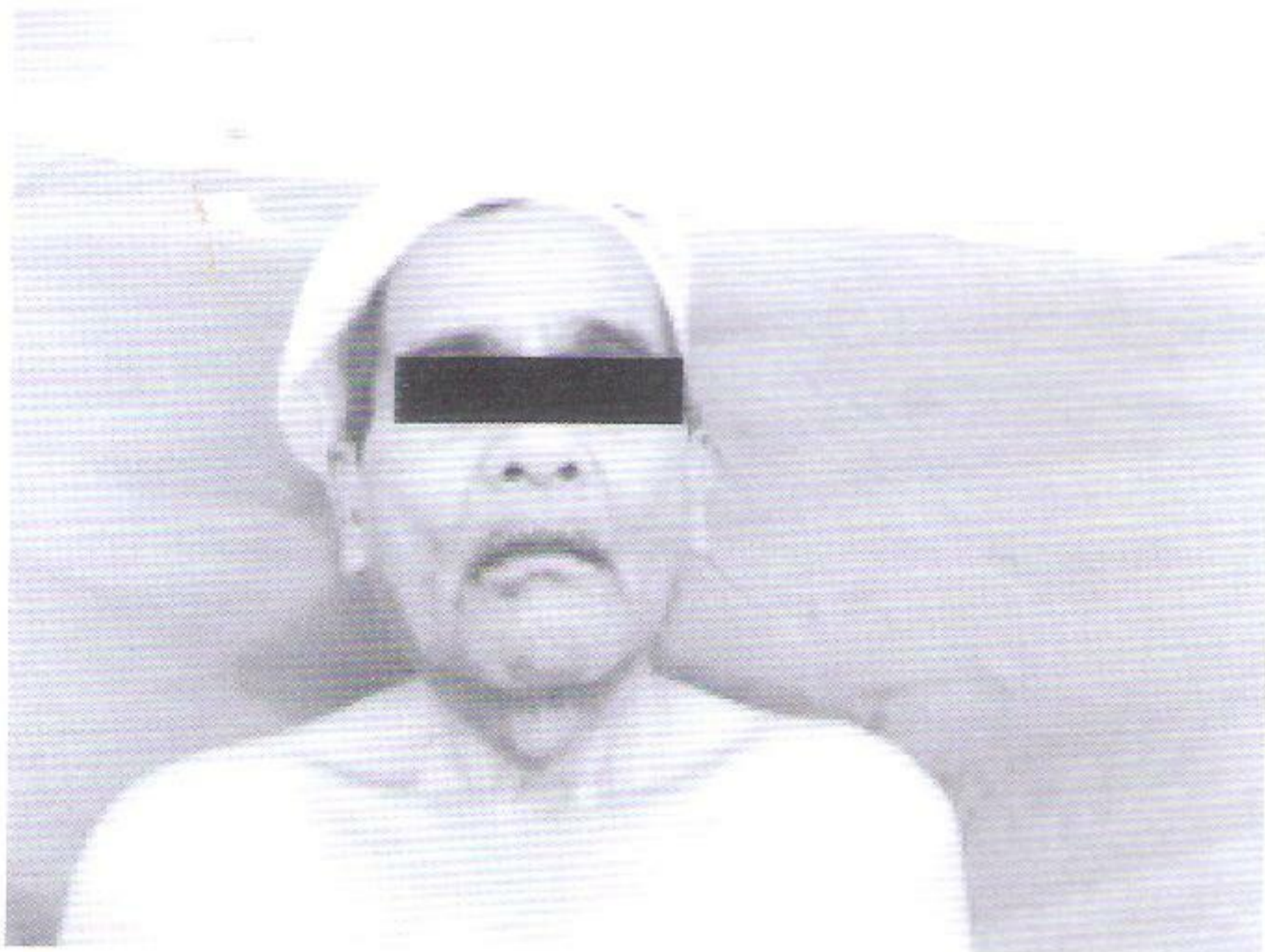

Picture: Patient of Ankylosing Spondylitis with restricted neck mobility.

## REFERENCES

1. Benumof JL. Laryngeal mask airway and the ASA difficult airway algorithm. *Anesthesiology* 1996;84:686-99.
2. Defalque RJ, Hyder ML. Laryngeal mask airway in severe cervical ankylosis. *Can J Anaesth* 1997;44:305-7.
3. Schuschning C, Walzl B, Erlacher W, Reddy B, Stoik W, Kapral S. Intubating laryngeal mask and rapid sequence induction in patients with cervical injury. *Anaesthesia* 1997;54:787-97.
4. Hsin ST, Chen CH, Juan CH, Tseng KW, Oh CH, Tsou MY. A modified method of intubation of a patient with Ankylosing Spondylitis using Intubating Laryngeal Mask Airway (LMA-Fastrach)-A case report. *Acta Anaesthesiol Sin* 2001;39:179-82.
5. Langeron O, Semjen F, Bourgain JL, A, Cros AM. Comparison of Intubating laryngeal mask airway with fiberoptic intubation in anticipated difficult airway management. *Anesthesiology* 2001;94:968-72.
6. Joo HS, Kapoor S, Rose DK, Naik VN. The Intubating laryngeal mask airway versus awake fiberoptic intubation in patients with difficult airways. *Anesth Analg* 2001;92:1342-46.
7. Asai T, Wagle AV, Staay M. Placement of Intubating laryngeal mask airway is easier than laryngeal mask airway in manual in line neck stabilization. *Br J Anaesth* 1999;82:712-4.
8. Lucas DN, Yentis SM. A comparison of the Intubating laryngeal mask airway with a standard tracheal tube for fiberoptic intubation *Anaesthesia* 2000;55:358-61.
9. Brain AI, Verghese C, Addy EV. The Intubating laryngeal mask, II: A preliminary clinical report of a new means of Intubating the trachea. *Br. J. Anaesth* 1997;79:704-9.
10. Lu PP, Brimbacombe J, Ho CY, Shyr MH, Liu HP. The Intubating laryngeal mask airway in severe ankylosing spondylitis. *Can J. Anaesth* 2001;48:1015-19.
11. Cross AM, Colonbani S. Preliminary study of intubation with a new laryngeal mask for difficult intubation *Anesthesiology* 1992;87:A482.
12. Murashima K, Fukulome T, Brimbacombe J. A comparison of two silicone reinforced tracheal tube with different bevels for use with Intubating laryngeal mask airway. *Anaesthesia* 1999;54:1198-200.
13. Lu PP, Yang CH, Ho CY, Shyr MH. The Intubating laryngeal mask airway: a comparison of insertion technique with conventional tracheal tube. *Can J Anaesth* 2000;47:849-53.

14. Kundra P, Sujata N , Ravishanker M. Conventional tracheal tube for insertion through the Intubating laryngeal mask airway. *Anesth Analg* 2005;100:284-8.
15. Dimitriou V, Voyagis GS, Grosomanidis V, Brimbacombe J. Feasibility of flexible lightwand guided tracheal intubation with Intubating laryngeal mask airway during out of hospital cardiopulmonary resuscitation by an emergency physician. *Eur J Anaesthesiol.* 2006;23:76-9.
16. Ishimura H, Minami K, Sata T. Impossible insertion of laryngeal mask airway and oropharyngeal axes. *Anesthesiology* 1995;83:867-869.
17. Olmez G, Nazaroglu H, Arslan SG, Ozyilmaz MA, Turghanoglu AD. Difficulties and failure of laryngeal mask insertion in a patient with Ankylosing Spondylitis. *Turk J Med Sci* 2004;34:349-52.

---

Editor's Note: "Editorial Board is thankful for permission to reprint this article from IAForum-Online Journal of Anaesthesiology by Indian Anaesthetist forum."

---

